**Dr. Kotlerman - X-rays**

**Dementia Patients**



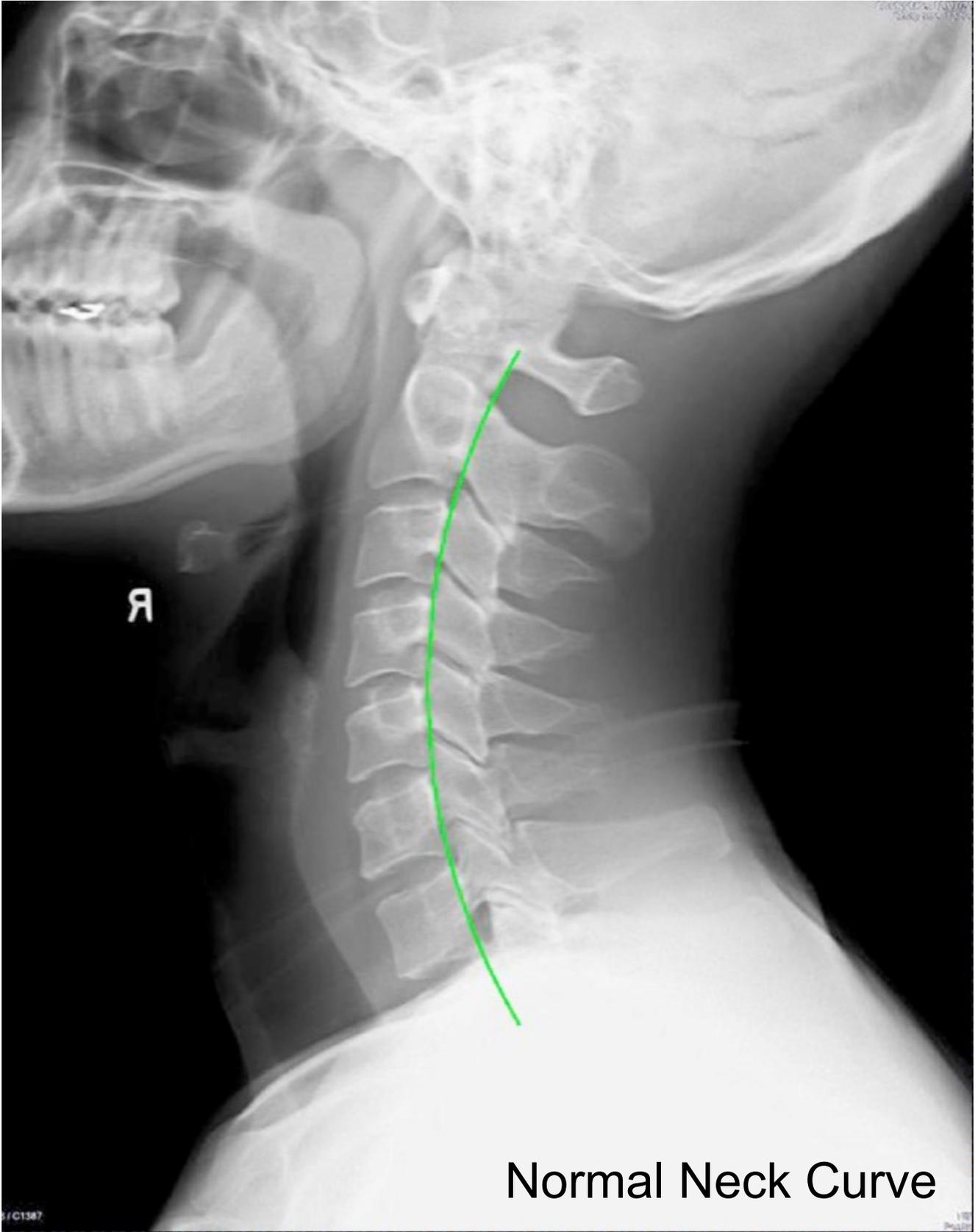

Normal Neck Curve



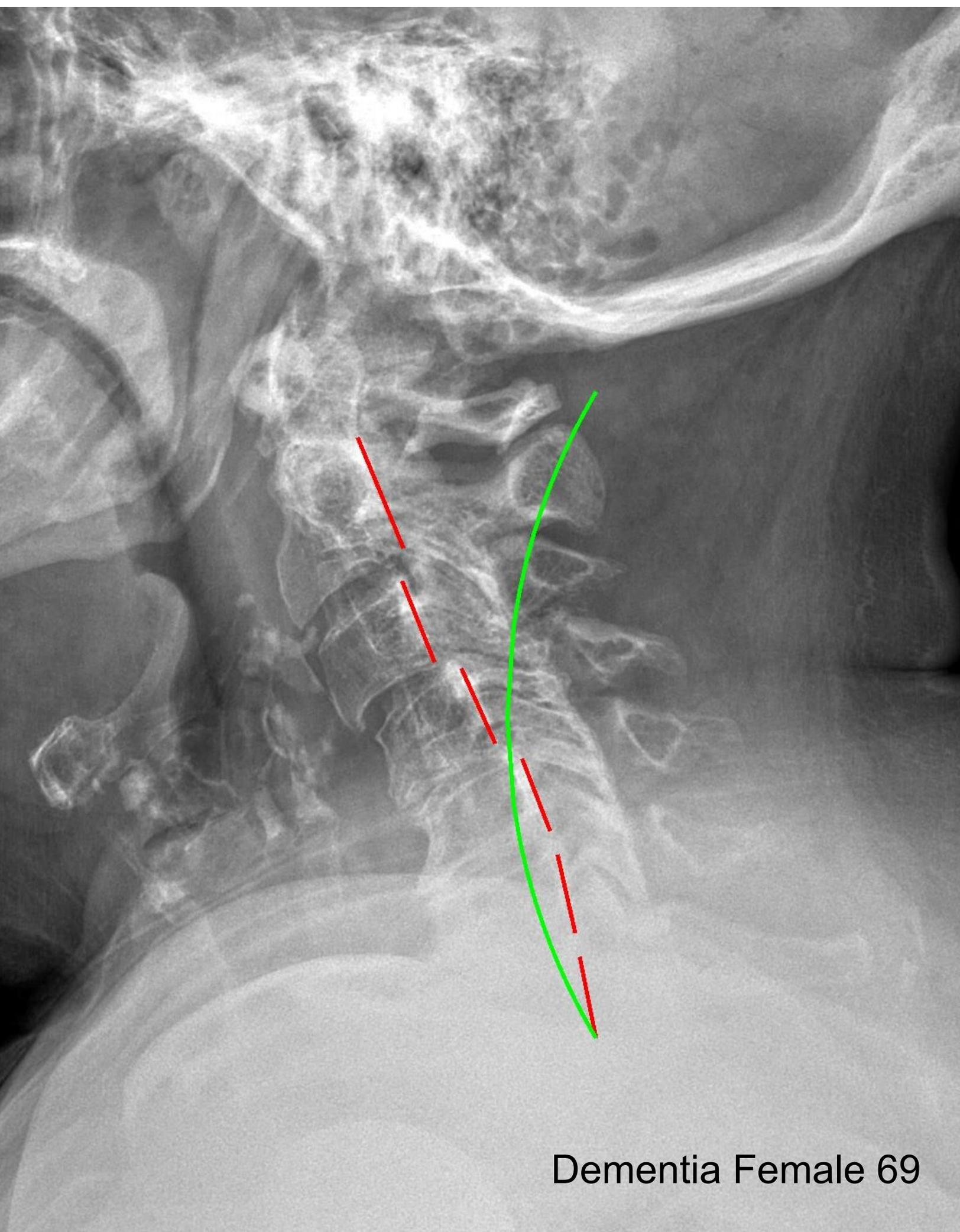

Dementia Female 69



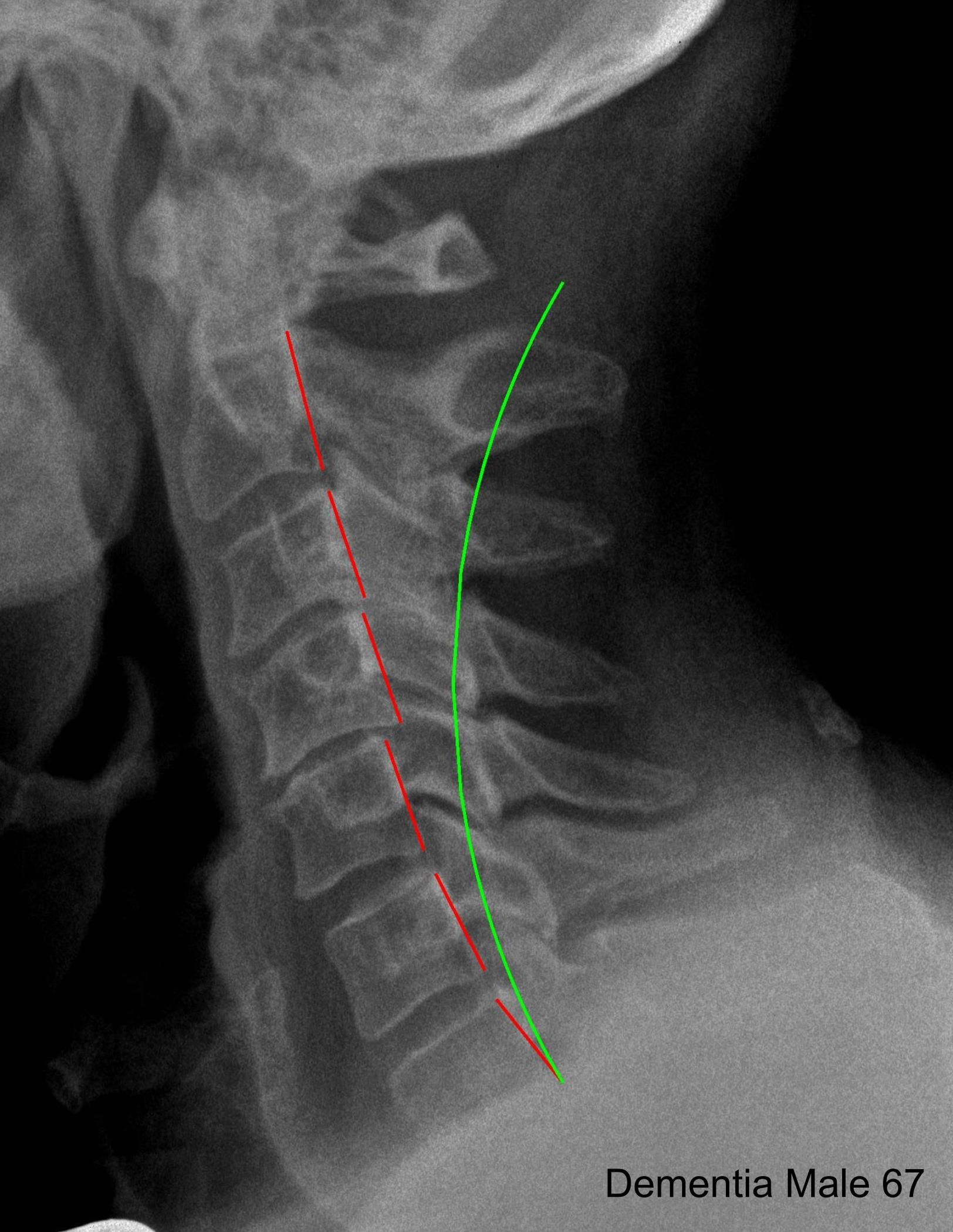

Dementia Male 67



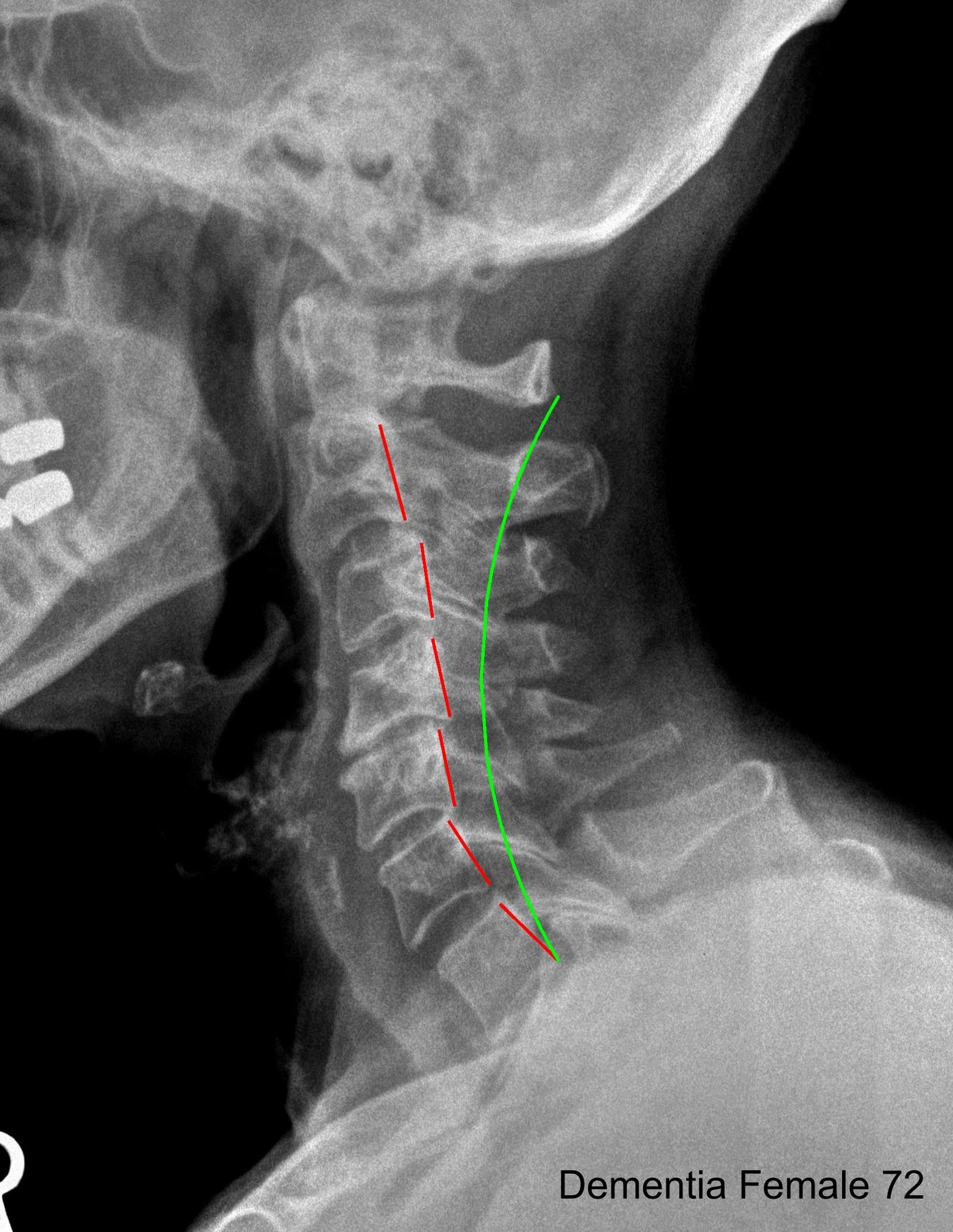

Dementia Female 72



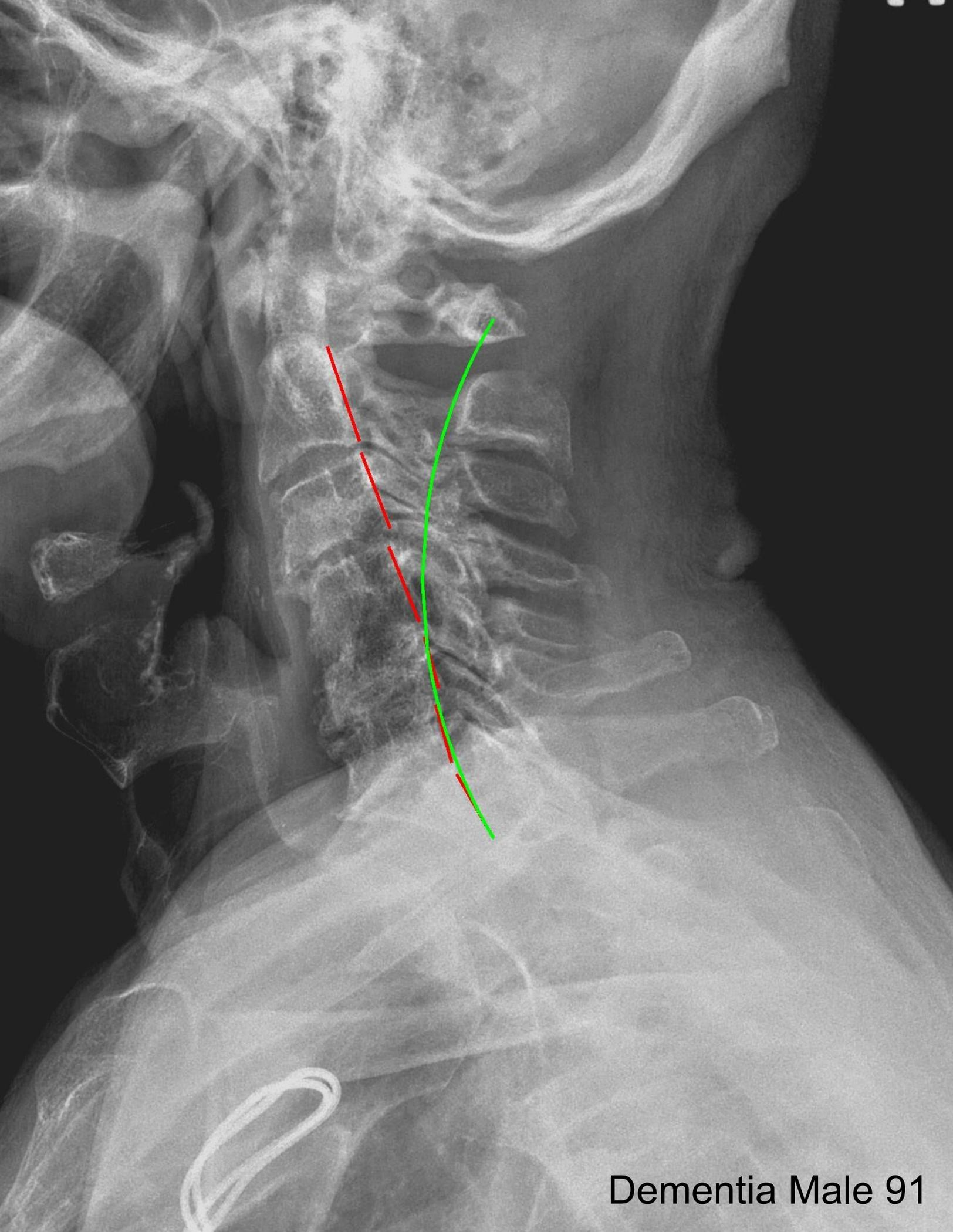

Dementia Male 91